

Introduction to Point of Care Ultrasound (POCUS)

James Chen MD MBA Senior Associate Consultant

No Disclosures

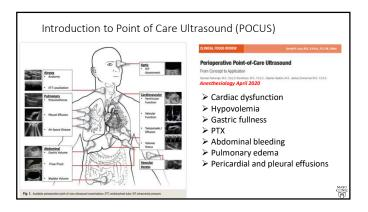

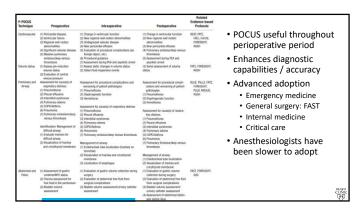

Gastric Ultrasound

Anecdotal Case Prior to ASA Guidelines — GI P Agonists 50 yo F robotic hysterectomy for endometrial hyperplasia PMHX: BMI 37,65, DM2, HTN & OSA Medications: Trizepatide (Mounjaro) 12.5 mg/0.5 mL pen injector injection (LD 2 days) Metformin, HCTZ, pregabalin, oxycodone 5 mg PRN (LD 1 day), sertraline No GERD symptoms, but feels full sooner Appropriately NPO, but... 1 day prior: eggs for dinner; chicken noodle soup w/ carrots for funch 2 days prior: chill w/ beans 3 days prior: carrots and homemade pizza with olives Courtesy of Brian Beam MD – Mayo Rochester

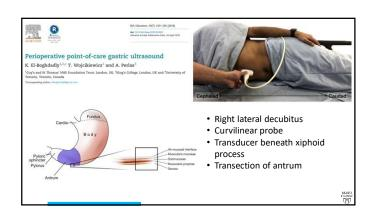

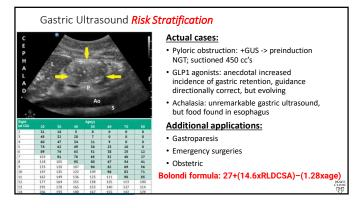

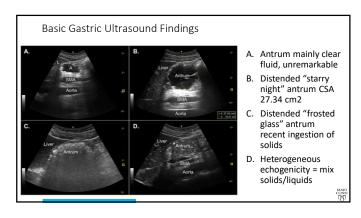

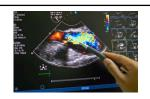

Focused Cardiac Ultrasound (FoCUS)

So Many Examples Past 6 Years

- \bullet Assess the spectrum of volume status multiple times daily in ICU
 - -Worsening EF in known HF; diuresis
 - -Hyperdynamic heart; likely needs volume
- ACLS ->
 - —Acute MI in LAD
 - -Pulmonary embolism
- Change surgical management
- Tamponade

So Many Examples Past 6 Years

- Aortic regurgitation mistaken for stenosis preoperatively
- Clot in transit in burn patient
- HOCM w/ SAM in severe hyponatremia
- Cardiac vegetations in stroke
- VSD after MI in LAD

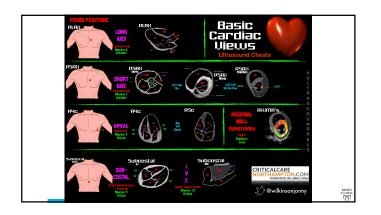

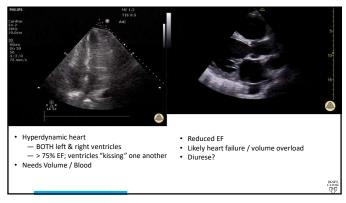

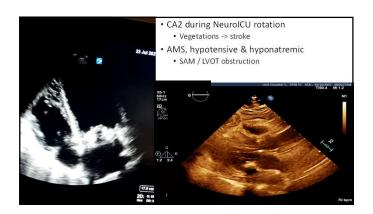

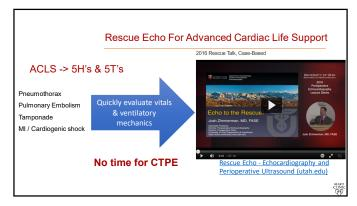

Airway Ultrasound

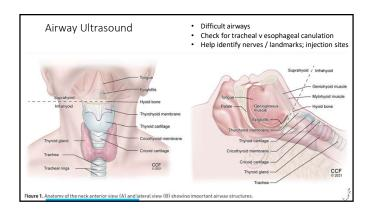

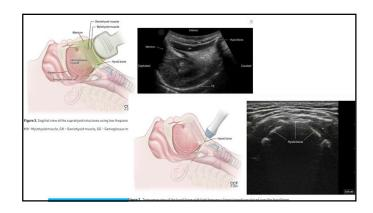

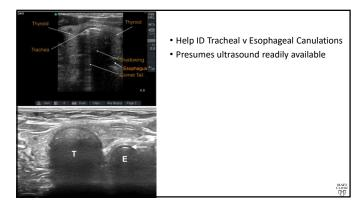

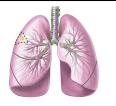

Bedside Lung Ultrasound Exam (BLUE)



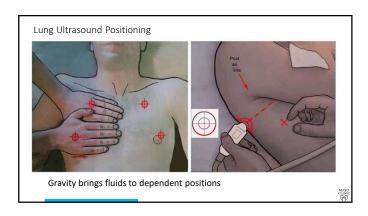

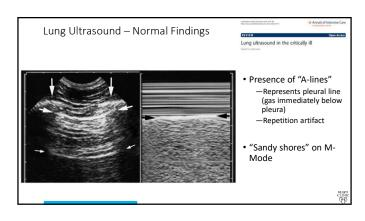

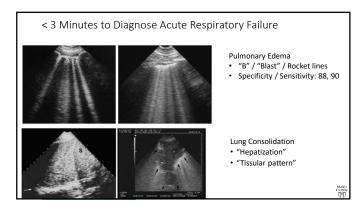

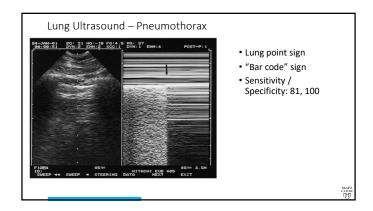

As a profession, we've been slower to adopt...

- Critical mass of bench-strength to teach / reinforce trainees
- Guidelines have also been slow to emerge even though clinically proven to be useful
- Anesthesia-focused learning materials have been slow
- ABA Applied OSCE evolving
- Cycle of delayed adoption

Probably going to stay ugly for a while until this gets better



Pushing Forward

- Learn more about POCUS
- Incorporate into your daily practice
 - Focus in on one area to start
 - · Lung, gastric easier to learn
- Cardiac may take longer
 Make it clinically relevant
- Encourage ASA POCUS Certification
- NMBE Examinations
 - Special Exam for Critical Care
 - Transesophageal Echocardiogram

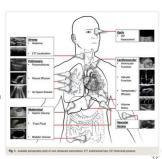

Resources

- ASA POCUS Certification
- American Society of Echocardiography (ASE)
- American Society of Regional Anesthesia (ASRA)
- Society of Critical Care Anesthesia (SCCM)
- Toronto Hospital Virtual Echocardiography
- CHEST
- University of Utah

Thank you for your attention
Please feel free to reach out to me anytime

James Chen c: 502-608-6140 chen.james@mayo.edu



